



Unveiling T-Cell Prolymphocytic Leukaemia: A Comprehensive Case Study on Diagnostic Markers and Challenges

**Balasuriya B L T^{a++*}, Madusanke G G S^{a++},
Fernando D C P^{a++}, Kulasooriya G G P N^{a++}
and Kariyawasan C C^{a#}**

^a *Department of Haematology, Sri Jayewardenepura General Hospital, Sri Lanka.*

Authors' contributions

This work was carried out in collaboration among all authors. All authors read and approved the final manuscript.

Article Information

DOI: <https://doi.org/10.9734/irjo/2024/v7i2167>

Open Peer Review History:

This journal follows the Advanced Open Peer Review policy. Identity of the Reviewers, Editor(s) and additional Reviewers, peer review comments, different versions of the manuscript, comments of the editors, etc are available here: <https://www.sdiarticle5.com/review-history/127220>

Case Report

Received: 01/10/2024
Accepted: 03/12/2024
Published: 06/12/2024

ABSTRACT

Background: T-PLL is a rare T cell Chronic Lymphoproliferative disorder (T-CLPD), representing about 2% of mature lymphocytic leukaemia in adults over age of 30 years, with a median diagnosis age of 65 years. It commonly presents with symptoms like hepatosplenomegaly, generalized lymphadenopathy and occasionally skin infiltration or serous effusion.

⁺⁺ *Medical Laboratory Technologist;*

[#] *Consultant Haematologist;*

^{*} *Corresponding author: E-mail: Thushara.balasuriya8@gmail.com;*

Cite as: B L T, Balasuriya, Madusanke G G S, Fernando D C P, Kulasooriya G G P N, and Kariyawasan C C. 2024. "Unveiling T-Cell Prolymphocytic Leukaemia: A Comprehensive Case Study on Diagnostic Markers and Challenges". *International Research Journal of Oncology* 7 (2):275-83. <https://doi.org/10.9734/irjo/2024/v7i2167>.

Methods: The subject, a 40-year-old male, presented with symptoms such as high white blood cell counts, anemia, lymphadenopathy, and hepatosplenomegaly. A peripheral blood sample was subjected to flow cytometric immunophenotyping to assess the expression of T-cell markers, including CD2, CD3, CD4, CD5, CD7, CD8 and CD38. The analysis focused on characteristic marker profiles consistent with T-PLL.

Results: Flow cytometry revealed a mature T-cell immunophenotype with CD2+, CD3 (dim to negative), CD4+, CD5+, CD7+, and CD38 (strongly positive). The CD4+/CD8- profile was noted, with rare co-expression of CD4 and CD8 observed in this case. These findings supported a diagnosis of T-PLL, aligning with known immunophenotypic features, including dim or absent surface CD3 expression which is commonly associated with T-PLL.

Conclusion: Flow cytometry is essential in the accurate diagnosis of T-PLL, providing the detailed immunophenotypic insights that enable differentiation from other lymphoproliferative disorders. This case underscores the importance of understanding T-PLL's characteristic markers in guiding diagnosis and management.

Keywords: Flow cytometry immunophenotyping; T-cell prolymphocytic leukaemia; T-PLL; T-CLPD.

1. INTRODUCTION

"T-cell prolymphocytic leukemia (T-PLL) is an extremely rare T-Cell Chronic Lymphoproliferative disorder, accounting for approximately 2% of cases of mature lymphocytic leukaemias in adults aged >30 years" [1]. "And the median patient age is 65 years. It is very uncommon among young individuals aged less than 30 years. It is characterized by the proliferation of small to medium sized prolymphocytes with a mature post-thymic T-cell phenotype, involving the peripheral blood and bone marrow" [2,3].

"Most patients were present with hepatosplenomegaly and generalized lymphadenopathy. Skin infiltration is seen in 20% of cases and serous effusions in a minority" [4]. "Absolute lymphocytosis is common in peripheral blood and bone marrow (often more than $100 \times 10^3/\mu\text{L}$)" [5]. Most patients were present with thrombocytopenia and anemia. A predominance of small to medium sized lymphoid cells with non-granular basophilic cytoplasm; round, oval, or markedly irregular nuclei, and visible nucleoli are seen in the peripheral blood films.

The diagnosis of T-PLL is difficult only based on peripheral blood and bone marrow histology. Flowcytometry immunophenotyping (FCI) plays an important role in the detection of T-PLL. Characteristic expression of Cluster of Differentiation (CD) markers are the key factors which involving accurate diagnosis of T-PLL.

Peripheral T Lymphocytes in T-PLL are Terminal deoxynucleotidyl transferase (TDT) negative [6]. And they are usually positive for CD2, CD5 and

CD7; the surface membrane expression of CD3 may be weak [2].

Malignant T cells in T-PLL are CD4-positive and CD8-negative in 60% of cases. In 25% of cases, they coexpress both CD4 and CD8, while 15% are CD4-negative and CD8-positive [2]. This is an aggressive malignancy with a median survival of 1 to 2 years.

T-PLL is crucial when monitoring patients, evaluating their survival outcomes, and assessing their response to conventional therapies. Numerous studies have demonstrated that higher prolymphocytic counts are associated with poorer survival outcomes and increased resistance to treatment [7,8]. T-PLL poses challenges in differentiation based solely on morphology. Flow cytometry is considered the gold-standard tool for the diagnosis and prognosis of haematological malignancies [9].

The aim of this case study is to describe an extremely rare case of T-PLL with the flowcytometry immunophenotyping pattern.

2. CASE PRESENTATION

This report was of a 40-year-old male patient. He was admitted to the Sri Jayewardanapura General Hospital, Colombo, Sri Lanka with the history of rapidly increasing leukocytosis, anemia, generalized lymphadenopathy and hepatosplenomegaly. Full Blood Count (FBC) and immunophenotyping by flowcytometry were performed.

Investigations of peripheral blood revealed White Blood Cells (WBC) of $154 \times 10^3/\mu\text{L}$, platelet count of $19 \times 10^3/\mu\text{L}$, absolute count of lymphocytes is $138.6 \times 10^3/\mu\text{L}$ (90%).

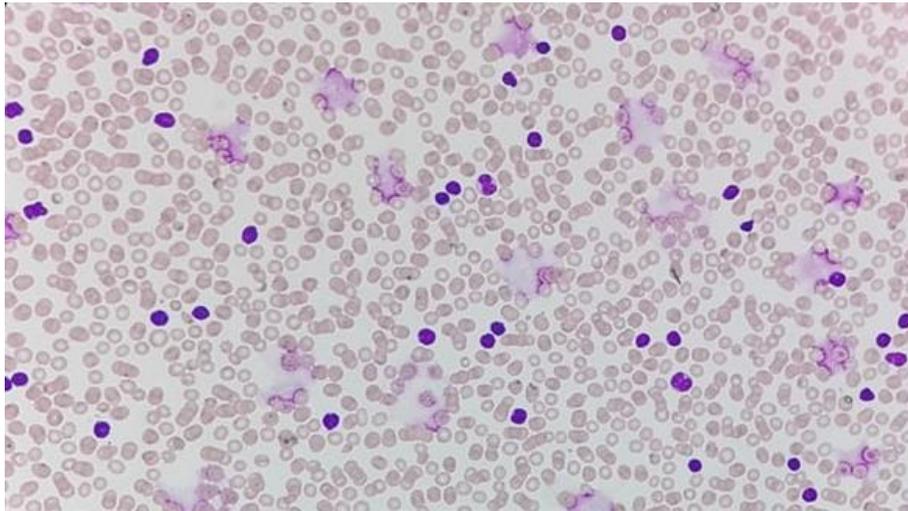

Fig. 1. Morphology of peripheral blood (High power)

Many atypical lymphoid cells characterized by small to medium cells with relatively clumped chromatin and small nucleoli were noted in the stained blood film. Smudge cells were also observed [10].

The flow cytometry immunophenotyping was performed on bone marrow aspirate. The reagents used to detect expression of CD markers were selected following the guidelines [2] and Euro Flow 8-color antibody panels for immunophenotyping of hematological

malignancies and the validated protocols given by Becton Dickinson (BD) Bioscience, India [11].

The flow cytometer was configured with three lasers to detect up to eight colors. The computer workstation was equipped with a calibrated machine for quality control.

Live cells were gated by CD45 and two distinct populations as lymphocytes and granulocytes were identified. Lymphocytes were gated by smCD3 and CD19.

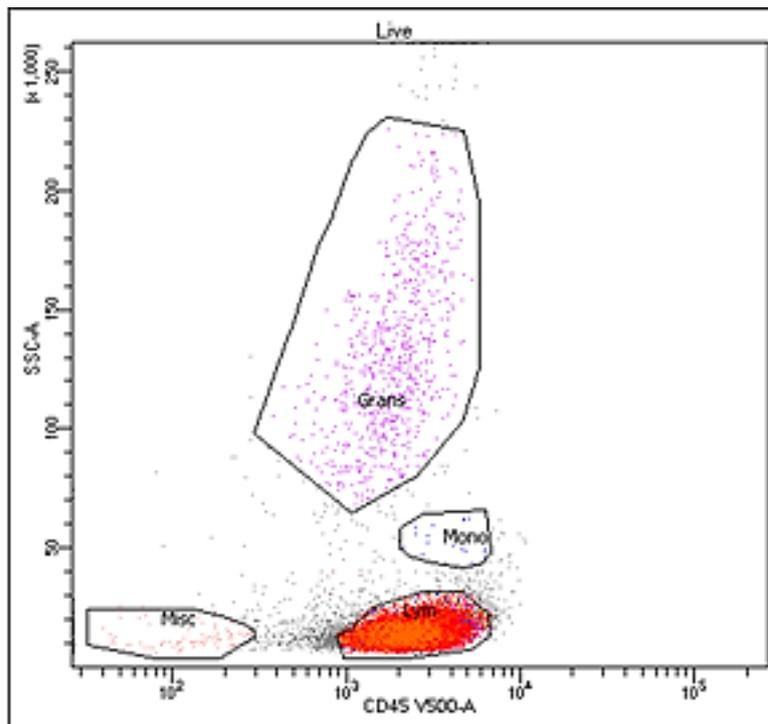

Fig. 2. CD45 gated cells

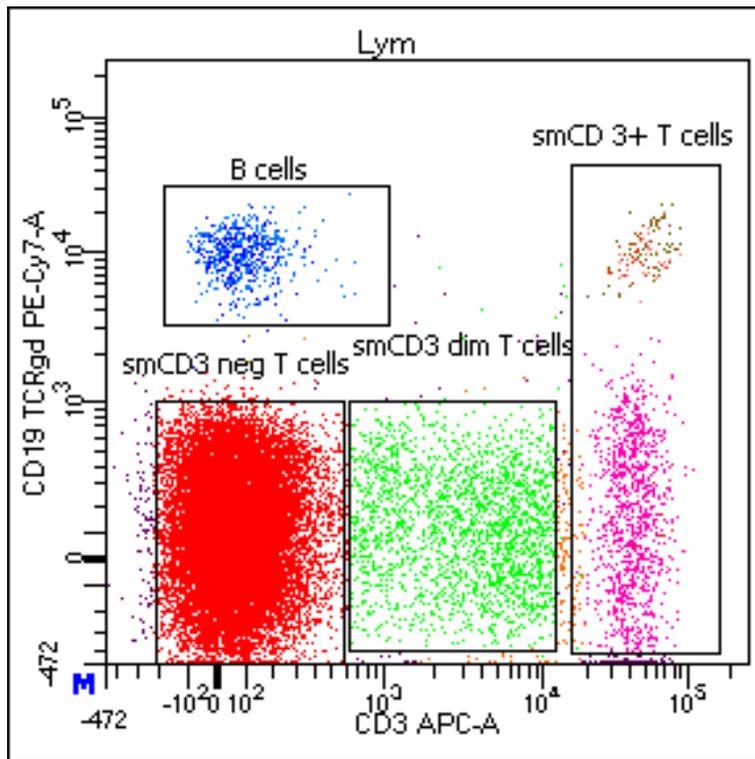

Fig. 3. CD3, CD19, TCRgd gated lymphocytes

CD45 gated lymphoid cells (92.2%) revealed a non-clonal B cell population of 2.6% with a normal NK cell population of 2%

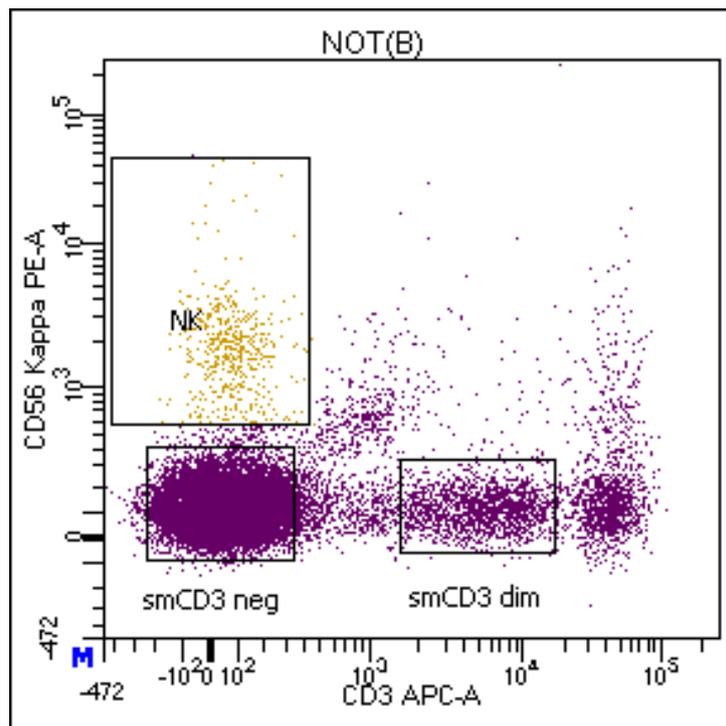

Fig. 4. CD3, CD56 gated T cells and NK cells

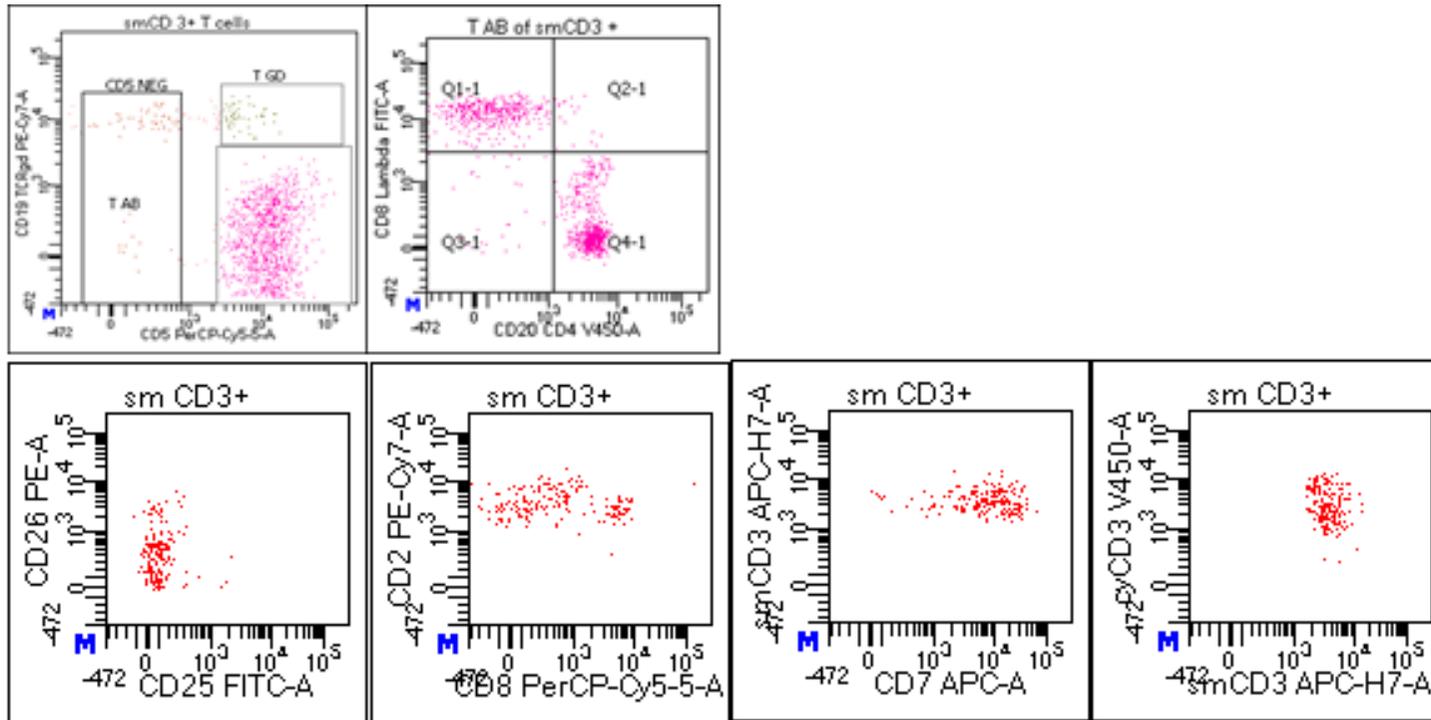

Fig. 5. CD markers expression of smCD3 positive T cells

A population of T cells (6%) showed dim positivity for smCD3 with TCR $\alpha\beta$ expression, positive expression for CD2, CD5, CD7, CD4 and dim expression of CD8 T cell population revealed, a small population of smCD3 positive cells (4%) with TCR $\alpha\beta$ expression, positive pan T cell antigens and positive CD4 and CD8 expression

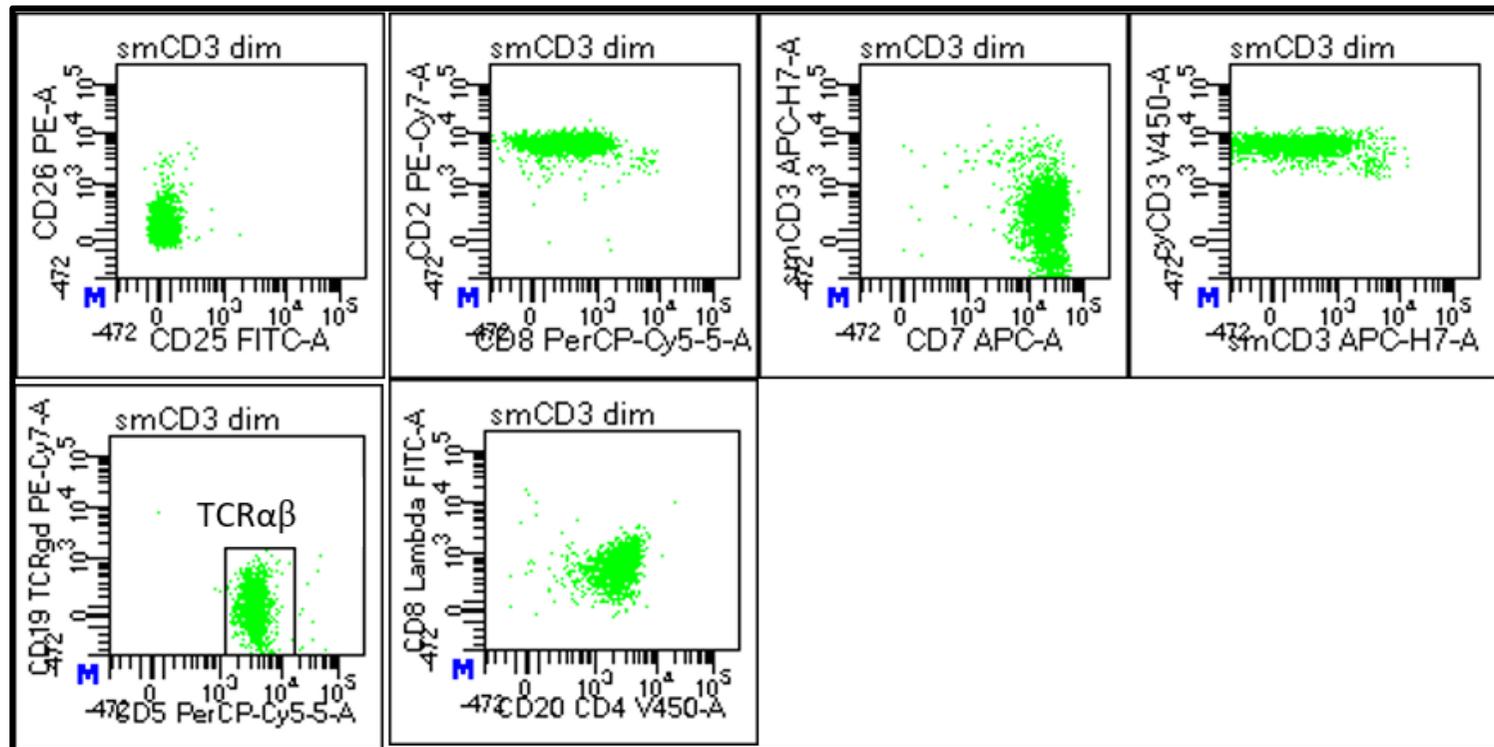

Fig. 6. CD markers expression of smCD3 dim positive T cells

Strong positivity for CD38 noted indicating T cell activation. The larger T cell population of (76%) showed negativity for smCD3 with TCR $\alpha\beta$ expression, positive expression for CD2, CD5, CD7, CD4 & dim expression for CD8

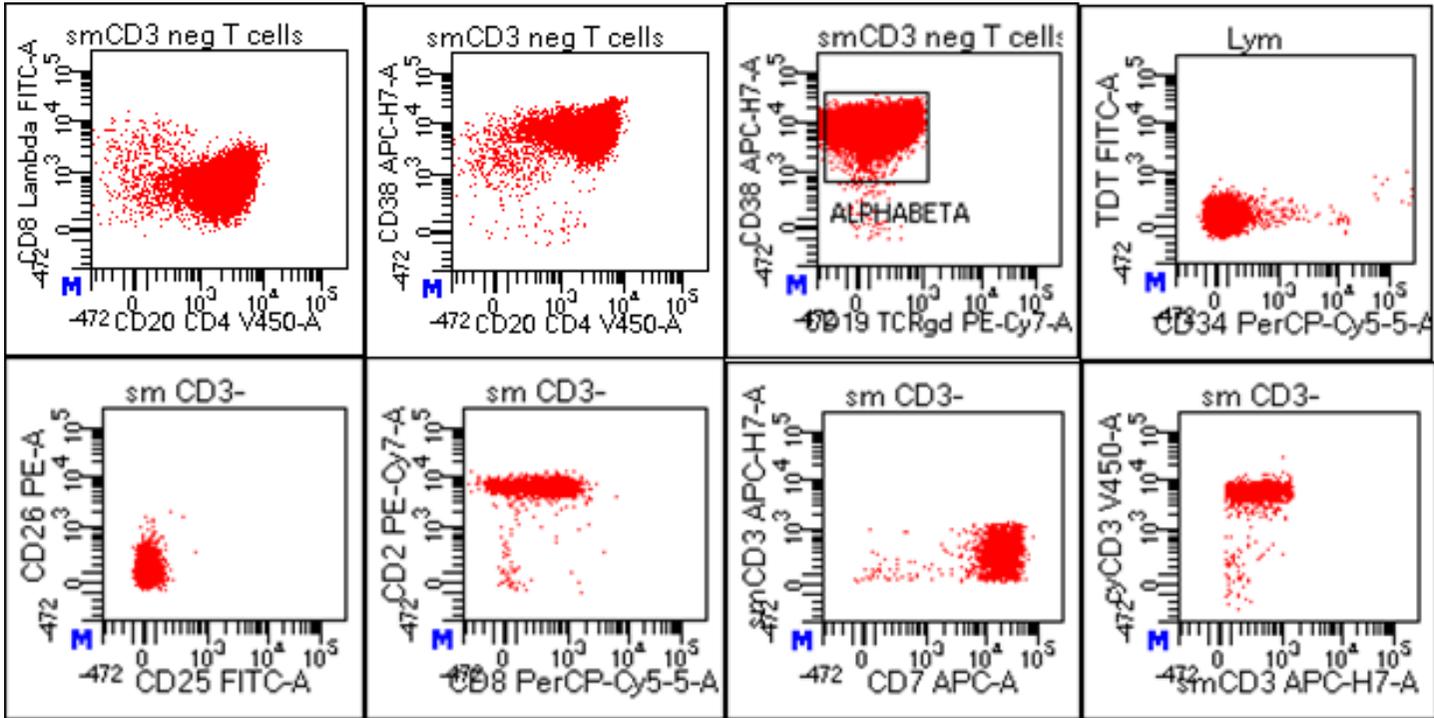

Fig. 7. CD markers expression of smCD3 negative T cells

Strong positivity for CD38 noted indicating T cell activation in smCD3 negative T cells. The total T cell population was positive for cy CD3, negative for CD34 & TDT

3. DISCUSSION

"In our study T-PLL exhibits a TDT negative, mature T-cell immunophenotype (CD2+, CD5+, CD7+, CD16–, and CD56-) and co-expresses CD4 and CD8. The leukemic lymphocytes are generally CD4+/CD8- in majority of cases and a CD4-/CD8- phenotype has also been reported in very rare cases" [12]. "CD7 is also generally highly expressed. The cells of T-PLL patients are mostly the TCR $\alpha\beta$ phenotype. Only rare cases of TCR $\gamma\delta$ expression have been reported" [3].

"Surface membrane CD3 may be lacking T-PLL cells, but they are always found in the cytoplasm. It causes to the positive of expression cyCD3. Such cyCD3 expression can be expected in immature T cells that do not yet express the CD3 antigen on the cell surface membrane" [5,13–15].

"In T-PLL, markers related to T-cell activation, such as CD25, CD38 may or may not be expressed" [16]. "Our study showed negative expression of CD25 with bright positivity of CD38. The weak expression of surface membrane CD3 and CD45, expression of both CD4 and CD8, and bright expression CD7 suggest that T-cell prolymphocytes might be at an intermediate stage of differentiation between thymic and post-thymic T cells" [5]. "In our case a high CD45 expression is revealed yet some rare cases have reported with the lower expression of CD45" [16].

"T-PLL is a rare disease with a poor prognosis. Flowcytometry has led to better characterization of the cells involved in this disease and cytogenetics and molecular biology have revealed much about its pathophysiology" [5].

"The diagnosis of T-PLL presents several challenges due to the overlap of its symptoms with those of other conditions and the complexity of the diagnostic criteria involved. Initial assessments typically involve a comprehensive review of personal and family medical histories, physical examinations and symptom evaluation including fatigue, night sweats, weight loss and other general signs common to various leukemias" [17,18].

"Symptoms of T-PLL can be quite nonspecific, often mirroring those of chronic lymphocytic leukemia (CLL) and other lymphoproliferative disorders. Common symptoms include swollen lymph nodes, an enlarged spleen or liver and abnormal blood counts, such as elevated white blood cell counts and low red blood cell counts" [18].

Consequently, distinguishing T-PLL from other hematological conditions necessitates meticulous examination and additional testing like flow cytometry which is an evidence of T-cell clonality.

"Testing for genetic abnormalities plays a critical role in the diagnosis of T-PLL. Procedures like fluorescence in situ hybridization (FISH) are employed to identify specific genetic markers associated with the disease" [19]. "Additionally, molecular profiling can reveal mutations that further support the diagnosis" [5].

4. CONCLUSION

In keeping with the morphological features and negativity for immature markers, the findings favour a diagnosis of T-chronic lymphoproliferative disorder. With a dim to negative smCD3 activity more in favours the diagnosis of T-Prolymphocytic leukaemia.

CONSENT

As per international standards or university standards, patient(s) written consent has been collected and preserved by the author(s).

ETHICAL APPROVAL

As per international standards or university standards written ethical approval has been collected and preserved by the author(s).

DISCLAIMER (ARTIFICIAL INTELLIGENCE)

Author(s) hereby declare that NO generative AI technologies such as Large Language Models (ChatGPT, COPILOT, etc.) and text-to-image generators have been used during the writing or editing of this manuscript.

COMPETING INTERESTS

Authors have declared that no competing interests exist.

REFERENCES

1. Delgado J, Buston JG, Jimenez MC, Quevedo E, Hernandez-Navarro F. Are activation markers (CD25, CD38 and CD103) predictive of sensitivity to purine analogues in patients with T-cell prolymphocytic leukemia and other lymphoproliferative disorders? *Leuk Lymphoma*. 2002;43(12):2331–4.
2. Nagtegaal ID, Odze RD, Klimstra D, Paradis V, Rugge M, Schirmacher P. WHO

- classification of tumours of haematopoietic and lymphoid tissues, 4th edition (IARC WHO Classification of Tumours, Volume 2). Histopathology. 2017;417.
3. Matutes E, Brito-Babapulle V, Swansbury J, Ellis J, Morilla R, Dearden C. Clinical and laboratory features of 78 cases of T-prolymphocytic leukemia. *Blood*. 1991;78(12):3269–74.
 4. Garand R, Goasguen J, Brizard A, Buisine J, Charpentier A, Claisse JF. Indolent course as a relatively frequent presentation in T-prolymphocytic leukaemia. *Br J Haematol*. 1998;103(2):488–94.
 5. Laribi K, Lemaire P, Sandrini J, De Materre AB. Advances in the understanding and management of T-cell prolymphocytic leukemia. *Oncotarget*. 2017;8(61):104664–86.
 6. Uchida T, Kawachi Y. B-cell prolymphocytic leukemia. *Ryoikibetsu Shokogun Shirizu*. 1998;75246(22 Pt 3):99–101.
 7. Jain P, Aoki E, Keating M, Wierda WG, O'Brien S, Gonzalez GN. Characteristics, outcomes, prognostic factors and treatment of patients with T-cell prolymphocytic leukemia (T-PLL). *Ann Oncol*. 2017;28(7):1554–9.
 8. Gutierrez M, Bladek P, Goksu B, Murga-Zamalloa C, Bixby D, Wilcox R. T-cell prolymphocytic leukemia: Diagnosis, pathogenesis, and treatment. *Int J Mol Sci*. 2023;24(15).
 9. Tembhare PR, Chatterjee G, Chaturvedi A, Dasgupta N, Khanka T, Verma S. Critical role of flow cytometric immunophenotyping in the diagnosis, subtyping, and staging of T-Cell/NK-Cell Non-Hodgkin's Lymphoma in Real-World Practice: A Study of 232 Cases From a Tertiary Cancer Center in India. *Front Oncol*. 2022;12:1–22.
 10. Vivekanandarajah A, Atallah JP, Gupta S. T-cell prolymphocytic leukaemia (T-PLL): A rare disease with a grave prognosis. *BMJ Case Rep*. 2013;1–3.
 11. Kalina T, Flores-Montero J, Van Der Velden VHJ, Martin-Ayuso M, Böttcher S, Ritgen M,. EuroFlow standardization of flow cytometer instrument settings and immunophenotyping protocols. *Leukemia*. 2012;26(9):1986–2010.
 12. Sun S, Fang W. Current understandings on T-cell prolymphocytic leukemia and its association with TCL1 proto-oncogene. *Biomed Pharmacother*. 2020;126:110107.
 13. Matutes E. T-cell prolymphocytic leukemia. *Cancer Control*. 1998;5(1):19–24.
 14. Gorczyca W, Weisberger J, Liu Z, Tsang P, Hossein M, Wu CD. An approach to diagnosis of t-cell lymphoproliferative disorders by flow cytometry. *Clin Cytom*. 2002;50(3):177–90.
 15. Van Dongen J, Krissansen G, Wolvers-Tettero I, Comans-Bitter W, Adriaansen H, Hooijkaas H. Cytoplasmic expression of the CD3 antigen as a diagnostic marker for immature T-cell malignancies. *Blood*. 1988;71(3):603–12.
 16. Chen X, Cherian S. Immunophenotypic characterization of T-cell prolymphocytic leukemia. *Am J Clin Pathol*. 2013;140(5):727–35.
 17. Gjelberg HK, Helgeland L, Liseth K, Micci F, Sandnes M, Russnes HG. Long-Smoldering T-prolymphocytic Leukemia : A Case Report and a Review of the Literature. 2023;10007–18.
 18. Braun T, Dechow A, Friedrich G, Seifert M, Stachelscheid J, Herling M. Advanced pathogenetic concepts in t-cell prolymphocytic leukemia and their translational impact. *Front Oncol*. 2021;11:1–8.
 19. Hu L, Ru K, Zhang L, Huang Y, Zhu X, Liu H. Fluorescence in situ hybridization (FISH): An increasingly demanded tool for biomarker research and personalized medicine. *Biomark Res*. 2014;2(1):1–13.

Disclaimer/Publisher's Note: The statements, opinions and data contained in all publications are solely those of the individual author(s) and contributor(s) and not of the publisher and/or the editor(s). This publisher and/or the editor(s) disclaim responsibility for any injury to people or property resulting from any ideas, methods, instructions or products referred to in the content.

© Copyright (2024): Author(s). The licensee is the journal publisher. This is an Open Access article distributed under the terms of the Creative Commons Attribution License (<http://creativecommons.org/licenses/by/4.0>), which permits unrestricted use, distribution, and reproduction in any medium, provided the original work is properly cited.

Peer-review history:

The peer review history for this paper can be accessed here:

<https://www.sdiarticle5.com/review-history/127220>